

Complex Systemic and Pulmonary Venous Anomalies: A Multimodality Imaging Case Report

Anomalías sistémicas y venosas pulmonares complejas: un caso clínico con imágenes multimodales

MARGARIDA CASTRO^{1,2}, RODRIGO ARANIBAR MARTINEZ^{2,3*}, ALBERTO BOUZAS MOSQUERA ALBERTO³

A 69-year-old male with a history of bicuspid aortic valve replacement presented with progressive right-sided heart failure. Transthoracic echocardiography revealed severe right heart enlargement and dysfunction with suspicion of an interatrial shunt (Fig. 1A-B). Transesophageal echocardiography (TEE) identified a superior sinus venous atrial septal defect (SVASD), coronary sinus dilatation, and a persistent left superior vena cava (PLSVC), with absence of right superior pulmonary venous drainage into the left atrium.

Cardiac computed tomography (CT) confirmed the SVASD and revealed a PLSVC draining into a dilated coronary sinus, with partial anomalous pulmonary venous drainage (PAPVD) of the right superior pulmonary vein and an accessory middle lobe vein draining

into the superior vena cava (Fig. 1C-E). Dilatation of the pulmonary trunk was also noted, consistent with pulmonary hypertension.

The coexistence of SVASD, PAPVD, PLSVC, and bicuspid aortic valve is exceptionally rare, with no previous reports describing this combination. SVASD is frequently associated with venous anomalies such as PAPVD and PLSVC. (1,2). This unique constellation of congenital defects highlights how one anomaly often coexists with others and underscores the pivotal role of multimodality imaging in accurate diagnosis and preoperative planning. (3)

Ethical considerations

The authors obtained informed consent from the patient.

Fig. 1. Transthoracic echocardiogram showing a dilated coronary sinus (CS) (A) and marked right ventricular enlargement (RV) (B). Cardiac CT demonstrating a superior sinus venous atrial septal defect (SVASD) (C). Three-dimensional cardiac CT reconstruction showing the left superior (LSPV), left inferior (LIPV), and right inferior (RIPV) pulmonary veins draining into the left atrium (LA), whereas the right superior pulmonary vein (RSPV) and the accessory middle lobe pulmonary vein (MLPV) drain anomalously into the superior vena cava (SVC) (D-E).



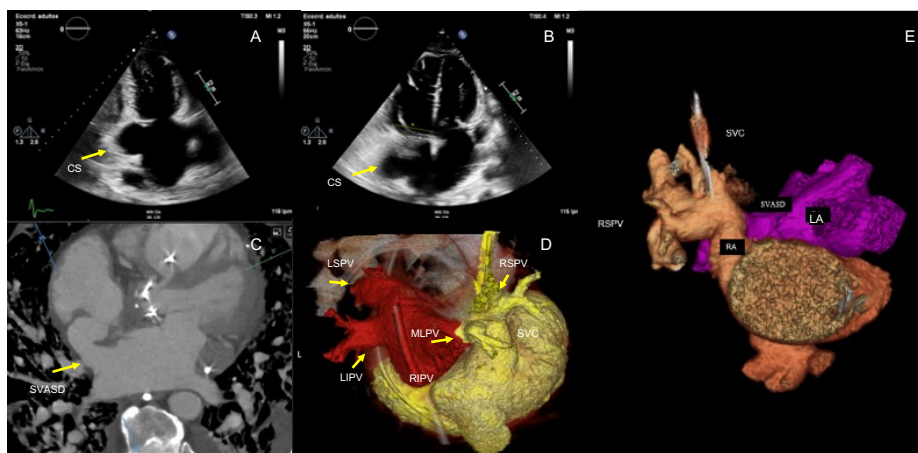

Rev Argent Cardiol 2025;93:461-462. <https://doi.org/10.7775.rac.93.i5.20948>

Correspondence: Margarida Castro, Unidade Local de Saúde do Alto Ave, Guimarães, Portugal. R. dos Cutileiros 114, Creixomil, Portugal
Email: amargaridamcastro@gmail.com

*both authors contributed equally to this article



<https://creativecommons.org/licenses/by-nc-sa/4.0/>

©Revista Argentina de Cardiología

¹ Cardiology, Hospital Senhora da Oliveira, Unidade Local de Saúde do Alto Ave, Guimarães, Portugal

² Intensive Medicine, Centro Hospitalario Universitario A Coruña, Coruña, España

³ Cardiology, Complejo Hospitalario Universitario A Coruña, Coruña, España

Conflicts of interest

None declared (See authors' conflicts of interest forms on the website).

REFERENCES

1. Gatzoulis MA, Webb GD, Daubeney PEF. *Diagnosis and Management of Adult Congenital Heart Disease*. 3rd ed. Philadelphia: Elsevier; 2018. p.182-6.
2. Ammash NM, Seward JB, Warnes CA, Connolly HM, O'Leary PW, Danielson GK. Partial anomalous pulmonary venous connection: diagnosis by transesophageal echocardiography. *J Am Coll Cardiol* 1997;29:1351-8. [https://doi.org/10.1016/S0735-1097\(97\)00035-5](https://doi.org/10.1016/S0735-1097(97)00035-5).
3. Saremi F, Gera A, Ho SY, Hijazi ZM, Sánchez-Quintana D. CT and MR imaging of the coronary sinus: normal anatomy and congenital anomalies. *Radiographics* 2012;32:991-1008. <https://doi.org/10.1148/rg.324115119>.